

Small bowel involvement by primary and secondary malignant melanoma

Report of three cases and review of the literature

Tomáš Douda¹, Stanislav Rejchrt¹, Věra Tyčová², Milan Široký¹, Jiří Cyrany¹, Marcela Kopáčová¹, František Langr², Eva Burešová³, Miroslav Zavoral⁴, Josef Dvořák⁵, Jan Bureš¹

¹ Clinical Centre, 2nd Department of Internal Medicine, Charles University Teaching Hospital, Hradec Králové, Czech Republic

² The Fingerland Institute of Pathology, Charles University Teaching Hospital, Hradec Králové, Czech Republic

³ Institute of Clinical Immunology and Allergology, Charles University Teaching Hospital, Hradec Králové, Czech Republic

⁴ 2nd Department of Internal Medicine, Central Military Hospital, Praha, Czech Republic

⁵ Department of Oncology and Radiotherapy, Charles University Teaching Hospital, Hradec Králové, Czech Republic

Douda T, Rejchrt S, Tyčová V, Široký M, Cyrany J, Kopáčová M, Langr F, Burešová E, Zavoral M, Bureš J. Small bowel involvement by primary and secondary malignant melanoma Report of three cases and review of the literature. Folia Gastroenterol Hepatol 2004; 2 (4): 184 - 189.

Abstract. Malignant melanoma is known by its unpredictability to metastasise to practically any organ. Among gastrointestinal involvement, the small bowel is affected in 30 - 75 % of cases. Primary malignancies of the small intestine in general are unusual, thus malignant melanoma alone represents a significant proportion of all neoplasms in the small bowel. Primary malignant melanoma of the small intestine was described only in few case reports. We describe three cases of small bowel involvement by primary and secondary malignant melanoma.

Key words: malignant melanoma, small intestine, enteroscopy

Douda T, Rejchrt S, Tyčová V, Široký M, Cyrany J, Kopáčová M, Langr F, Burešová E, Zavoral M, Bureš J. Postižení tenkého střeva primárním a sekundárním maligním melanomem. Popis tří případů a přehled literatury. Folia Gastroenterol Hepatol 2004; 2 (4): 184 - 189.

Souhrn. Maligní melanom může nepredikovatelně metastázovat prakticky do kteréhokoliv orgánu. U gastrointestinálních metastáz je tenké střevo postiženo ve 30 - 75 % případů. Vzhledem k tomu, že primární nádory tenkého střeva jsou vzácné, představuje postižení melanomem poměrně velkou část všech malignit tenkého střeva. Primární maligní melanom tenkého střeva však byl popsán pouze v několika málo kazuistikách. V našem sdělení přinášíme popis tří případů nemocných s primárním a sekundárním melanomem tenkého střeva.

Klíčová slova: maligní melanom, tenké střevo, enteroskopie

Primary malignant tumours of the small bowel are rare, they make up less than 1 % of all gastrointestinal malignancies and less than 3 % of all neoplasms (11,15). Malignant melanoma constitutes 1 - 3 % of all cancers (15,44). Its incidence is increasing among the Caucasian race (40). Malignant melanoma is known by its unpredictability to metastasise to practically any organ. Sixty percent of patients dying from melanoma have gastrointestinal involvement at autopsy, and 1 - 4 % of all melanoma patients have clinical, radiological or

endoscopic evidence of gastrointestinal involvement. Among gastrointestinal involvement, the small bowel is affected in 30 - 75 % of cases (9,11,31,44). As primary malignancies of the entire small intestine are rare and the small bowel is susceptible to metastatic spread of melanoma because of its rich blood and lymphatic supply, it is obvious that malignant melanoma alone represents a significant proportion of all neoplasms in the small bowel (9,11). Primary malignant melanoma of the small intestine has been described in only a few

case reports (1,4,5,7,17,18,20,23,27,34). We describe three different patients with small bowel involvement by primary and secondary malignant melanoma.

Case reports

In the first case, a 48-year-old male, presented with

dull abdominal pain, anorexia, weight loss and chronic anaemia was referred to enteroscopy for pathological finding in the duodeno-jejunal region found at enteroclysis. There were several ball-shaped tumorous deeply ulcerated lesions (so-called "bull's eye" appearance) in the proximal jejunum, 50 to 60 cm from the ligament



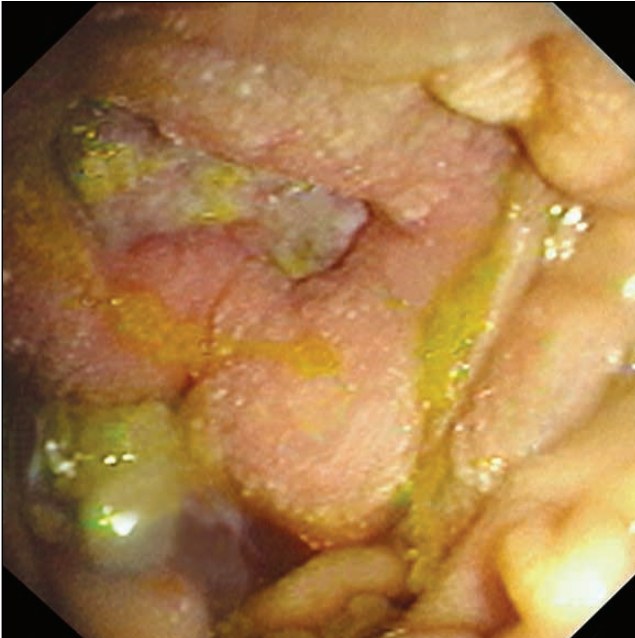

Figure 1
Primary malignant melanoma of the small bowel. Polypoid tumour of the proximal jejunum with a deep central ulcer.

Primární maligní melanom tenkého střeva. Polypoidní tumor proximálního jejunu s hlubokou centrální ulcerací.

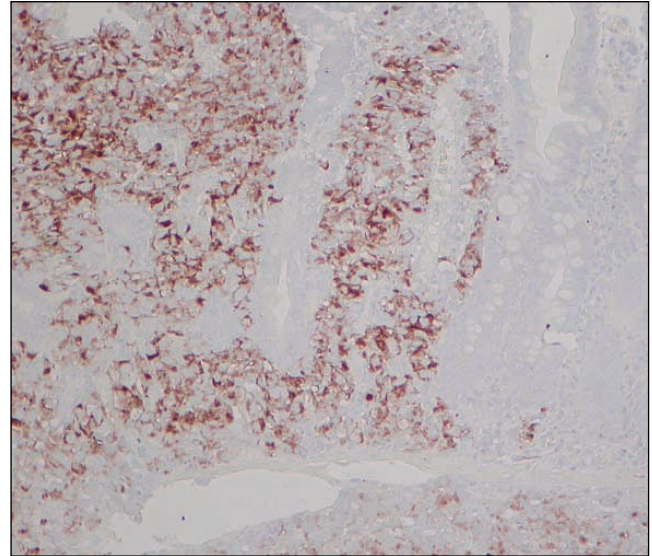

Figure 3
Primary malignant melanoma of the small bowel. Glycoprotein HMB-45 positivity within the tumorous cells. Immunohistochemistry.

Primární maligní melanom tenkého střeva. Průkaz glykoproteinu HMB-45 v nádorových buňkách. Imunohistochemie.

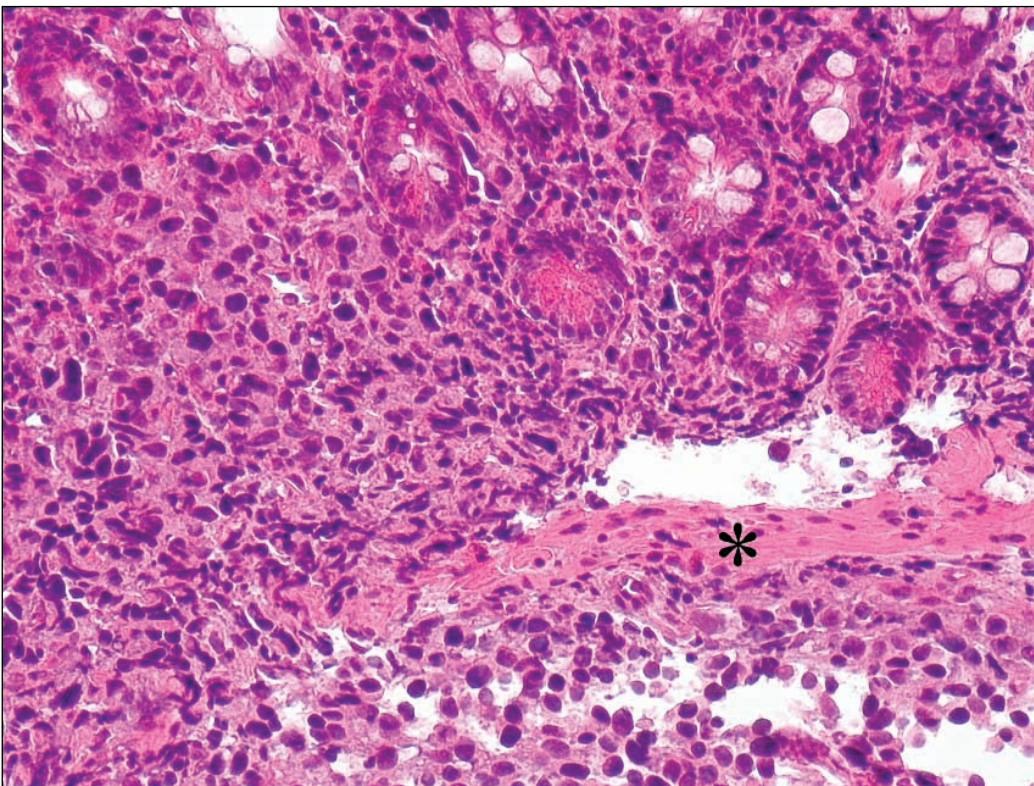

Figure 2
Primary malignant melanoma of the small bowel. Tumorous infiltration penetrates from mucosa through the lamina muscularis mucosae (asterisk) into submucosa. Haematoxylin-eosin.

Primární maligní melanom tenkého střeva. Nádorová infiltrace přestupuje ze sliznice přes lamina muscularis mucosae (hvězdička) do submukózy. Hematoxylin-eosin.

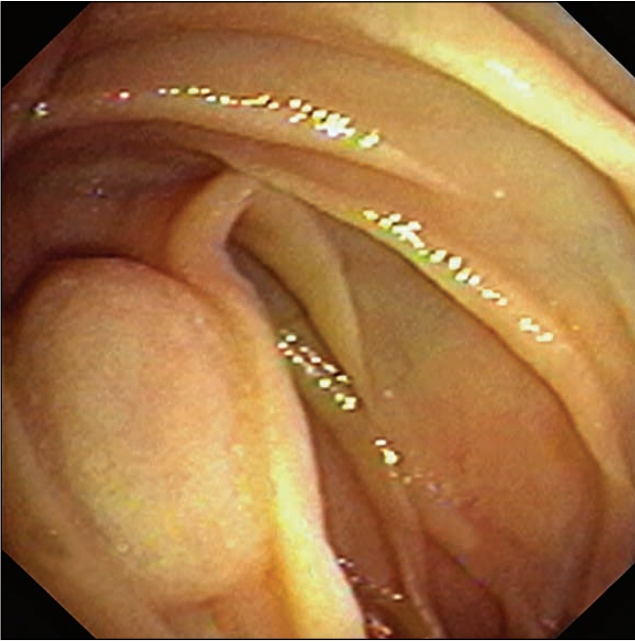

Figure 4
Satellite metastasis of primary jejunal melanoma into the duodenum. Small ball-shaped submucosal tumour (1 cm in diameter) of the pars ascendens duodeni (D4). The same patient as seen in Figs. 1 - 3.

Satelitní metastáza primárního melanomu jejunu do duodena. Malý kulovitý podslizniční tumor (1 cm v průměru) v pars ascendens duodeni (D4). Stejný nemocný jako na obr. 1 - 3.

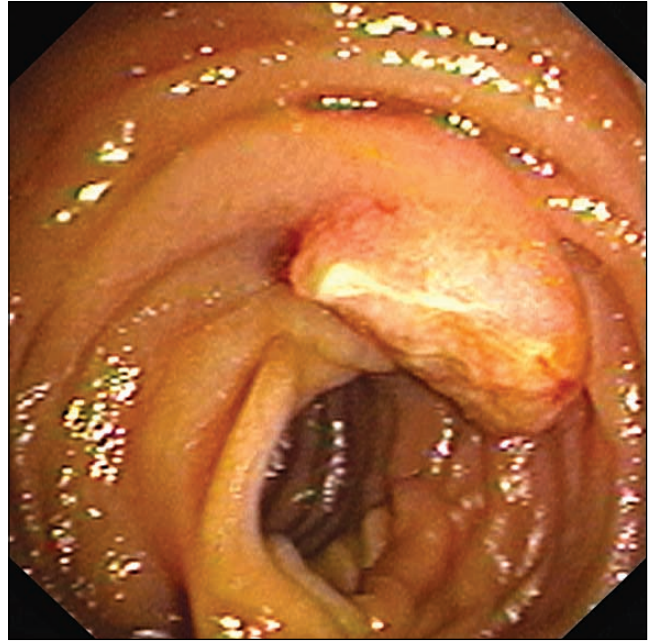

Figure 5
Metastasis of malignant melanoma to the small bowel. Fragile tumour of the proximal jejunum.

Metastáza maligního melanomu do tenkého střeva. Křehký tumor v proximálním jejunu.

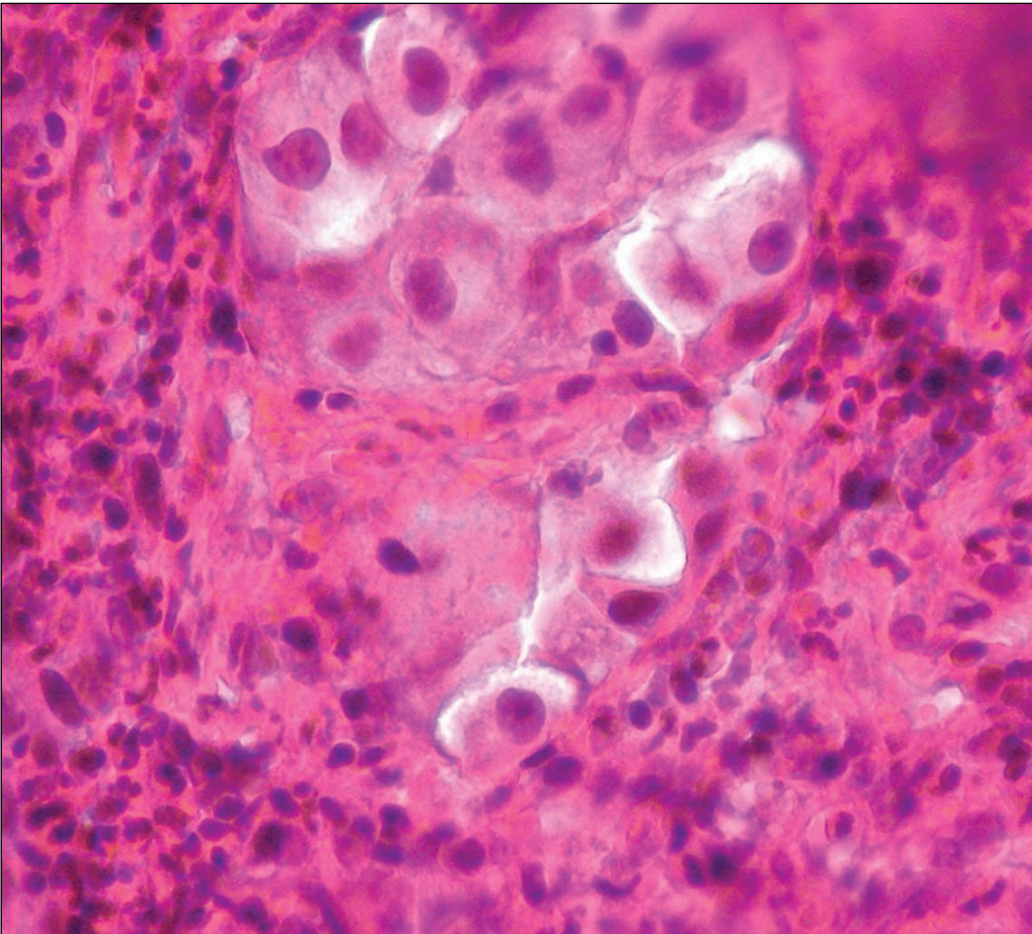

Figure 6
Metastasis of malignant melanoma to the small bowel. Cluster of melanoma cells in the lamina propria with surrounding inflammatory infiltration. The same patient as seen in Fig. 5. Haematoxylin-eosin.

Metastáza maligního melanomu do tenkého střeva. Trs melanomových buněk v lamina propria se zánětlivým infiltrátem v okolí. Stejný nemocný jako na obr. 5. Hematoxylin-eozin.



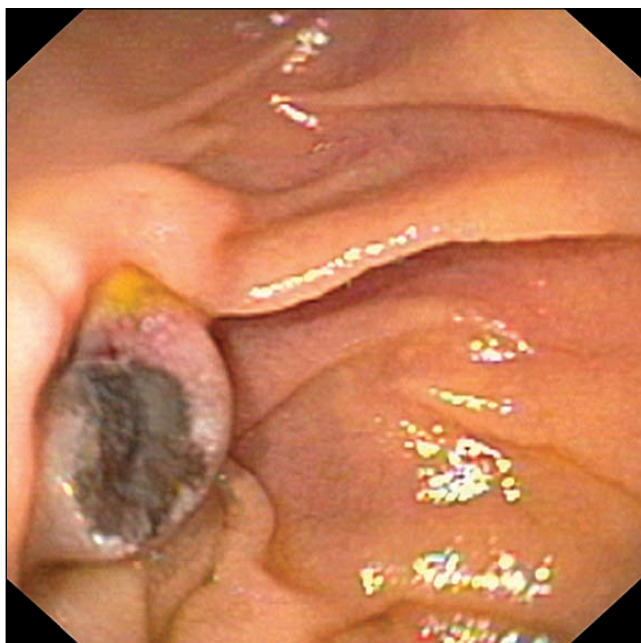

Figure 7

Metastasis of malignant melanoma to the small bowel. Ball-shaped tumour (1 cm in diameter) in the third part of the duodenum (pars horizontalis inferior duodeni) with an ulceration.

Metastáza maligního melanomu do tenkého střeva. Kulovitý tumor (1 cm v průměru) v pars horizontalis inferior duodeni (D3) s ulcerací.

of Treitz (Fig. 1) and a satellite metastasis into the duodenum (Fig. 4). Histology has recognized primary jejunal malignant melanoma (Fig. 2), melan A and HMB-45 (Fig. 3) were positive at immunohistochemistry. The patient had no previous history of skin melanoma, neither halo nevus nor other nevi had been excised.

In the second case, a 47-year-old male was referred for enteroscopy investigation because of obscure overt bleeding presented with melaena. The patient underwent radical extirpation of skin malignant melanoma in the abdominal region and three cerebral metastases were removed several months ago. An elevated discoid tough fragile tumour was found at push-enteroscopy beyond the duodeno-jejunal junction (Fig. 5). Histology revealed this lesion to be a metastatic amelanotic melanoma (Fig. 6). Melan A and S100 protein were positive at immunohistochemistry.

In the third case, a 64-year-old woman suffered for three years for generalized malignant melanoma (with multiple metastases to the liver, muscles and uterus). She was referred for upper GI endoscopy because of severe microcytic anaemia (haemoglobin 50 g/L). Metastasis of melanoma was found in the distal duodenum (Fig. 7). Melan A (Fig. 8) was positive at immunohistochemistry.

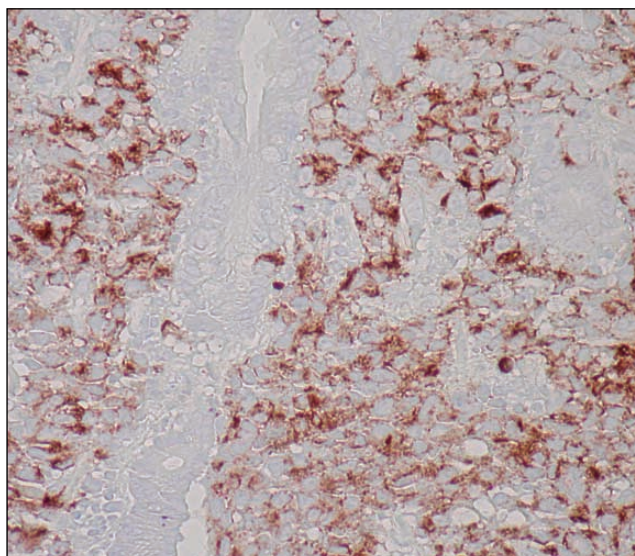

Figure 8

Metastasis of malignant melanoma to the small bowel. Melan A positivity within the tumorous cells. The same patient as seen in Fig. 7. Immunohistochemistry.

Metastáza maligního melanomu do tenkého střeva. Průkaz proteinu melan A v nádorových buňkách. Stejná nemocná jako na obr. 7. Imunohistochemie.

Discussion

The small intestine is the most common location of gastrointestinal metastasis from cutaneous malignant melanoma. On the other hand, primary melanoma originating in the small intestine is extremely rare (1, 4, 5, 7, 17, 18, 20, 23, 27, 34). An exceptional case of melanoma in Meckel's diverticulum has also been published (10). Malignant melanoma occurs at various locations, where melanocytes or melanoblasts are present - mostly in the skin, less frequently in the eye (choroids layer), leptomeninges, oral cavity, nasal mucosa, pharynx, oesophagus, bronchus, vaginal or anorectal mucosa (17,44). Primary skin melanoma lesions may precede secondary gastrointestinal involvement by many years, the possibility of undiscovered spontaneously regressing cutaneous lesion has been widely discussed (9,44). Cutaneous lesions, if discovered, precede the onset of gastrointestinal symptoms by an average of 4 years (9,15). Some small bowel melanomas occur without history of antecedent primary lesion and the possibility of primary small bowel melanoma is considered. We report three cases of melanoma involvement of the small intestine. We have concluded the first case as a primary small bowel melanoma while the two remaining patients have had metastases of cutaneous melanoma into the small intestine. All patients presented showed anaemia, either obs-

cure overt or obscure occult bleeding. According to literary data, patients with primary melanoma showed diffuse colicky abdominal pain, anorexia, weight loss, and anaemia or gastrointestinal bleeding (1, 4, 5, 7, 17, 18, 20, 23, 27, 34). Persons suffering from metastases of melanoma to the small intestine showed abdominal pain, nausea, vomiting, weight loss, obstructive jaundice, and microcytic anaemia or overt gastrointestinal bleeding (12, 19, 21, 25, 26, 28, 29, 31, 33, 35, 43, 45, 46). It can also mimic acute appendicitis, cause bowel obstruction or intussusception (13, 42), intestinal perforation (16), protein-losing enteropathy (30,37), malabsorption (6) or create encapsulating peritonitis (7). Bender et al. (8) reviewed a series of 32 melanoma patients with metastasis to the small intestine, the most common symptoms were abdominal pain (60 % patients), bowel obstruction (47 %), nausea and vomiting (41 %), gastrointestinal bleeding (30 %) and palpable abdominal mass (10 %). About 50 % with gastrointestinal metastases have three or fewer lesions (8). In another series of 68 subjects with gastrointestinal metastases from melanoma (out of 7,965 melanoma patients treated within a 20-year period) mostly showed anaemia (60 %) and abdominal pain (59 %) (2). The most frequently involved portion of the gastrointestinal tract was the small intestine (91 %) (2).

An analysis of 103 patients with small bowel malignant melanoma obtained from the Armed Forces Institute of Pathology files was carried out by means of regression analysis of age at melanoma small bowel involvement, and the authors concluded that involvement is most probably metastatic even in cases without a known primary tumour (15). Other authors (4, 10, 20, 23) consider primary sources in small bowel melanoblastic cells of the neural crest, which migrate to the ileum through the omphalomesenteric canal or neuroendocrine APUD system (amine precursor uptake and decarboxylation cells). These attractive hypotheses have been deconstructed by finding that such cells are derived from the endoderm and not the neural crest (15,17,44).

Histological recognition of malignant melanoma is realized by means of haematoxylin and eosin staining and confirmed histochemically by Masson Fontana stains, or by immunohistochemistry revealing positivity of the S-100 protein, glycoprote-

in HMB-45, Melan A, NK1/C3 or tyrosinase-related protein-2 (TRP-2) (22,36). The electron microscope demonstrates melanosomes and premelanosomes in the tumour cells (9,15). Histological criteria for primary melanoma highlight the proliferation of atypical junctional melanocytes. Atypical melanocytic cells in the basal layer extend in a "Pagetoid" fashion in the more superficial epithelium. Other indication of primary lesion is the presence of lymphocytes infiltration surrounding tumorous mass in immunocompetent patients (15,17). However, we have found this sign in the second case reported in this paper (see Fig. 6) that was definitely metastasis of cutaneous malignant melanoma to the small intestine.

Despite the fact that this issue still remains controversial, criteria for diagnosis of primary melanoma of the small intestine according Sachs et al. (32) are solitary tumour, no metastatic lesions other than those of regional lymph node and a disease free survival period of at least 12 months after diagnosis.

The prognosis of untreated metastatic melanoma is poor, 99 % of patients die within a year. Resection of gastrointestinal melanoma should be undertaken for potential prolongation of both overall and symptom-free survival (5-year survival rate up to 20 %) (2,14,21,24,31,41,46). Surgery, despite previously or simultaneously documented visceral metastases, may be beneficial, with palliation of symptoms in some 70 - 90 % of patients who undergo resection or bypass (2), although long-term survival remains poor. Complete resection of the entire visible tumour has resulted in prolonged survival compared to that of palliative resection or non-surgical medical management (2,3,9,21,24,44).

There is no effective immunotherapy and/or chemotherapy available and response rate is only about 10 - 20 %. Adjuvant therapy comprises interferon alfa, interleukin-2, vaccination with modified melanoma cells and high-dose chemotherapy with autologous bone marrow transplants (38,40). Laser photocoagulation or argon plasma-coagulation may be useful for patients with bleeding metastases (15,39,44).

Long-term survival may be accomplished with close follow-up and prompt surgical treatment. Patients with known melanoma who develop gastrointestinal symptoms or chronic blood loss should have full evaluation of their gastrointestinal tract.

REFERENCES

1. Abdmoulah M, Fandi L, Cayla JM, Benyahia N, Lab JP, Hakami F, Gouffier E. Primary melanoma of the small intestine (in French). *Gastroenterol Clin Biol* 1998; 22: 253 - 254.
2. Agrawal S, Yao T-J, Coit DG. Surgery for melanoma metastatic to the gastrointestinal tract. *Ann Surg Oncol* 1999; 6: 336 - 344.
3. Al-Sheneber IF, Meterissian SH, Loutfi A, Watters AK, Shibata HR. Small-bowel resection for metastatic melanoma. *Can J Surg* 1996; 39: 199 - 203.
4. Amar A, Jougon J, Edouard A, Laban P, Marry JP, Hillion G. Primary malignant melanoma of the small intestine (in French). *Gastroenterol Clin Biol* 1992; 16: 365 - 367.
5. Atmatzidis KS, Pavlidis TE, Papaziogas BT, Papaziogas TB. Primary malignant melanoma of the small intestine: report of a case. *Surg Today* 2002; 32: 831 - 833.
6. Baliellias C, Pagerols X, Curco N, Garcia-Font M, Forne M, Vives P. Metastatic malignant melanoma presenting as malabsorption. *Dig Dis Sci* 2002; 47: 122 - 124.
7. Bedioui H, Chatti K, Chahbani S, Bakhtari M, Said W, Maala N, Gordah NA, Ben Abdallah N, Bouziani A, Ben Alaya M. Encapsulating peritonitis revealing a primitive melanoma of small bowel: a case report (in French). *Ann Chir* 2004; 129: 244 - 247.
8. Bender GN, Maglinte DD, McLarney JH, Rex D, Kelvin FM. Malignant melanoma: patterns of metastasis to the small bowel, reliability of imaging studies, and clinical relevance. *Am J Gastroenterol* 2001; 96: 2392 - 2400.
9. Blecker D, Abraham S, Furth EE, Kochman ML. Melanoma in the gastrointestinal tract. *Am J Gastroenterol* 1999; 94: 3427 - 3433.
10. Bloch T, Tejada E, Brodhecker C. Malignant melanoma in Meckel's diverticulum. *Am J Clin Pathol* 1986; 86: 231 - 234.
11. Bureš J, Rejchrt S. Tumours of the small bowel (p 295 - 379). In: Bureš J, Rejchrt S et al. *Small Bowel Investigation and Atlas of Enteroscopy*. Praha: Grada Publishing, 2001.
12. Caballero-Mendoza E, Gallo-Reynoso S, Arista-Nasr J, Angeles-Angeles A. Obstructive jaundice as the first clinical manifestation of a metastatic malignant melanoma in the ampulla of Vater. *J Clin Gastroenterol* 1999; 29: 188 - 189.
13. Crippa S, Bovo G, Romano F, Mussi C, Uggeri F. Melanoma metastatic to the gallbladder and small bowel: report of a case and review of the literature. *Melanoma Res* 2004; 14: 427 - 430.
14. Dequanter D, Sales F, Legendre H, Lothaire P, Pector JC. Surgical resection for gastrointestinal metastatic melanoma (in French). *Ann Chir* 2004; 129: 278 - 288.
15. Elsayed AM, Albahra M, Nzeako UC, Sobin LH. Malignant melanomas in the small intestine: a study of 103 patients. *Am J Gastroenterol* 1996; 91: 1001 - 1006.
16. Ihde JK, Coit DG. Melanoma metastatic to stomach, small bowel, or colon. *Am J Surg* 1991; 162: 208 - 211.
17. Iijima S, Oka K, Sasaki M, Tateishi Y, Saito H, Sandoh N, Nihei T, Kawano H, Kawasaki T, Hakozaaki H, Mori N. Primary jejunal malignant melanoma first noticed because of the presence of parotid lymph node metastasis. *J Am Acad Dermatol* 2003; 49: 319 - 323.
18. Kadivar TF, Vanek VW, Krishnan EU. Primary malignant melanoma of the small bowel: a case study. *Am Surg* 1992; 58: 418 - 422.
19. Kadri N, Marie I, Chassagne P, Trivalle C, Doucet J, Bercoff E. Small bowel metastasis disclosing malignant melanoma (in French). *Rev Med Interne* 1995; 16: 278 - 279.
20. Khosrowshahi E, Horvath W. Primary malignant melanoma of the small intestine - a case report (in German). *Röntgenpraxis* 2002; 54: 220 - 223.
21. Klaase JM, Kroon BB. Surgery for melanoma metastatic to the gastrointestinal tract. *Br J Surg* 1990; 77: 60 - 61.
22. Kočan P, Jurkovič I, Böör A, Dudříková K, Krajčár R, Benický M, Kromyďaki A. Immunohistochemical study of melanocytic differentiation antigens in cutaneous malignant melanoma. A comparison of six commercial antibodies and one non-commercial antibody in nodular melanoma, superficially spreading melanoma and lentigo maligna melanoma (in Slovak). *Čes-Slov Patol* 2004; 40: 50 - 56.
23. Krausz MM, Ariel I, Behar AJ. Primary malignant melanoma of the small bowel and the APUD cell concept. *J Surg Oncol* 1978; 10: 283 - 288.
24. Krige JE, Nel PN, Hudson DA. Surgical treatment of metastatic melanoma of the small bowel. *Am Surg* 1996; 62: 658 - 663.
25. Mehta N, Shetty TS, Suhas U, Patnaik PS, Joshi R. Metastatic amelanotic melanoma. *Indian J Gastroenterol* 2002; 21: 160 - 161.
26. Meyers MO, Frey DJ, Levine EA. Pancreaticoduodenectomy for melanoma metastatic to the duodenum: a case report and review of the literature. *Am Surg* 1998; 64: 1174 - 1176.
27. Mittal VK, Bodzin JH. Primary malignant tumors of the small bowel. *Am J Surg* 1980; 140: 396 - 399.
28. Pacovský Z, Fait V. Distant metastasis of malignant melanoma in the small intestine: two case reports (in Czech). *Rozhl Chir* 1992; 71: 310 - 313.
29. Pirisi M, Leutner M, Grazioli S, Bartoli EG. A woman with anemia and a small-bowel obstruction. *Can Med Assoc J* 2004; 170: 788.
30. Raymond AR, Rorat E, Goldstein D, Lubat E, Strutynsky N, Gelb A. An unusual case of malignant melanoma of the small intestine. *Am J Gastroenterol* 1984; 79: 689 - 692.
31. Ricaniadis N, Konstadoulakis MM, Walsh D, Karakousis CP. Gastrointestinal metastases from malignant melanoma. *Surg Oncol* 1995; 4: 105 - 110.
32. Sachs DL, Lowe L, Chang AE, Carson E, Johnson TM. Do primary small intestinal melanoma exist? Report of a case. *J Am Acad Dermatol* 1999; 41: 1042 - 1044.
33. Sans M, Llach J, Bordas JM, Andreu V, Campo A, Castells A, Mondelo E, Teres J, Rodes J. Metastatic malignant melanoma of the papilla of Vater: an unusual case of obstructive cholestasis treated with biliary prostheses. *Endoscopy* 1996; 28: 791 - 792.
34. Schuchter LM, Green R, Fraker D. Primary and metastatic diseases in malignant melanoma of the gastrointestinal tract. *Curr Opin Oncol* 2000; 12: 181 - 185.
35. Seynaeve P, Mortelmans L, Fonck D, van der Molen AJ, Verschueren V. Small bowel metastases from malignant melanoma. *J Belge Radiol* 1994; 77: 126 - 127.
36. Shidham VB, Komorowski R, Macias V, Kaul S, Dawson G, Dzwierzynski WW. Optimization of an immunostaining protocol for the rapid intraoperative evaluation of melanoma sentinel lymph node imprint smears with the 'MCW melanoma cocktail'. *CytoJournal* 2004; 1: 2. Available from <http://www.cytojournal.com/content/1/1/2>
37. Sivaratnam DA, Pitman AG, Giles E, Lichtenstein M. The utility of Tc-99m dextran in the diagnosis and identification of melanoma metastases responsible for protein-losing enteropathy. *Clin Nucl Med* 2002; 27: 243 - 245.
38. Stoutenburg JP, Schrope B, Kaufman HL. Adjuvant therapy for malignant melanoma. *Expert Rev Anticancer Ther* 2004; 4: 823 - 835.
39. Taal BG, Westerman H, Boot H, Rankin EM. Clinical and endoscopic features of melanoma metastases in the upper GI tract. *Gastrointest Endosc* 1999; 50: 261 - 263.
40. Tsao H, Atkins MB, Sober AJ. Management of cutaneous melanoma. *N Engl J Med* 2004; 351: 998 - 1012.
41. Wade TP, Goodwin MN, Countryman DM, Johnson FE. Small bowel melanoma: extended survival with surgical management. *Eur J Surg Oncol* 1995; 21: 90 - 91.
42. Wilson BG, Anderson JR. Malignant melanoma involving the small bowel. *Postgrad Med J* 1986; 62: 355 - 357.
43. Wong LS, Boughli I, Odogwu S, Roberts PN. Metastatic melanoma of the small bowel as a cause of occult intestinal bleeding. *J Roy Coll Surg (Edinburgh)* 1999; 44: 341 - 343.
44. Woollons A, Derrick EK, Price ML, Darley CR. Gastrointestinal malignant melanoma. *Int J Dermatol* 1997; 36: 129 - 131.
45. Wulf V, Schröder HJ. Metastasis to the small intestine of malignant melanoma as a cause of intestinal hemorrhage (in German). *Zentrbl Chir* 1994; 119: 515 - 516.
46. Wysocki WM, Komorowski AL, Darasz Z. Gastrointestinal metastases from malignant melanoma: report of a case. *Surg Today* 2004; 34: 542 - 546.

Correspondence to / adresa pro korespondenci:

Tomáš Douđa, MD, Clinical Centre, 2nd Department of Medicine, Charles University Teaching Hospital, Sokolská 581, 500 05 Hradec Králové, Czech Republic.
E-mail: doudatom@fnhk.cz